Reversible Unusual bradyarrhythmia Associated with Hypothyroidism

P Baburaja, Thomson Antonya, B L Harikrishnana

a. Department of Medicine, Jubilee Mission Medical College & Research Institute, East Fort, Thrissur, Kerala.*

ABSTRACT

Published on 29th March 2010

A sixty year old lady presented with complaints of dizziness and syncope of two weeks duration. ECG abnormalities were noted which reversed with treatment with thyroxin.

Keywords: Bradyarrhythmia, Hypothyroidism, Binodal disease.

A sixty year old lady presented with complaints of dizziness and syncope of two weeks duration. She was feeling unwell for the past one year. There is no history of any chronic medical illnesses.

On examination, she was not pale and her temperature was normal. The pulse was 60 beats per minute, regular, and the blood pressure was 140/90mmHg. The JVP was normal. There was no cardiomegaly, the S1 was soft, S2 was normal and there was no S3 or S4. There were no murmurs there was no evidence of congestive heart failure. The examinations of other systems were unremarkable and the deep tendon reflexes were normally elicitable.

The investigations were as follows: Hb =10.5 g%, urea, creatinine and electrolytes were within normal limits. The thyroid function tests were as follows: T3 = 0.42 ng/ml, T4 = 3.2 micro g/dl, TSH = 60 micro IU/L

The initial ECG (Figure 1) shows sinus bradycardia, prolonged PR interval, varying p wave morphology and

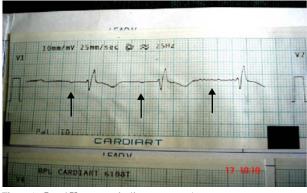

Figure 1. (Lead V₁; arrows indicate p waves)

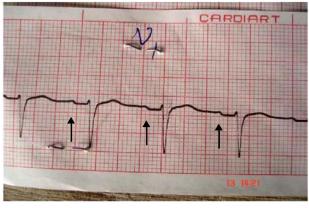

Figure 2. (Lead V,; arrows indicate p waves)

RBBB. These changes suggest I ° AV block wandering SA node and complete RBBB. The whole abnormality indicates bimodal disease and pan conduction abnormality.

The patient was started on l-thyroxine 100 micrograms daily. She was reviewed after four weeks. She was symptomatically much better and was not feeling dizzy any more. A repeat ECG showed normal sinus rhythm of 70 bpm. After l-thyroxine administration, the repeat ECG (Figure 2) shows sinus rhythm, with normal PR interval and no RBBB. Possible mechanisms of these ECG abnormalities could be infiltration of the conducting system of the heart by the myxomatous tissue, which is reversed after the administration of l-thyroxine. Usual cardiovascular manifestations of hypothyroidism are sinus bradycardia, cardiomegaly, pericardial effusion and rarely, dilated cardiomyopathy. Binodal disease and RBBB are very unusual manifestations.

Corresponding Author:

Dr. P Baburaj, Department of Medicine, Jubilee Mission Medical College & Research Institute, East Fort, Thrissur, Kerala. Pin-680005 Ph: 0487-2335236, 9895080516. Email: drpbaburaj@yahoo.co.in

^{*}See End Note for complete author details

END NOTE

Author Information

- Dr. P Baburaj, Department of Medicine, Jubilee Mission Medical College & Research Institute, East Fort, Thrissur, Kerala. Email: drpbaburaj@yahoo.co.in
- 2. Dr. Thomson Antony, Department of Medicine, Jubilee Mission Medical College & Research Institute, East Fort, Thrissur, Kerala.
- Dr. B L Harikrishnan, Department of Medicine, Jubilee Mission Medical College & Research Institute, East Fort, Thrissur, Kerala.

Conflict of Interest: None declared

Cite this article as: P Baburaj, Thomson Antony, B L Harikrishnan. Reversible Unusual bradyarrhythmia Associated with Hypothyroidism. Kerala Medical Journal. 2010 Mar 29;3(1):17-18

REFERENCES

- Braunwald E, editor. Heart disease: a textbook of cardiovascular medicine. Philadelphia: Saunders, 2001.
- Levy EG. Thyroid disease in elderly. Med Clin North Am 1991;75: 151-67.
- Singh JB, Starobin OE, Guerrant RL, Manders EK. Reversible atrioventricular block in myxedema. Chest. 1973 Apr;63(4):582–5.
- Schantz ET, Dubbs AW. Complete auriculoventricular block in myxedema with reversion to normal sinus rhythm on thyroid therapy. American Heart Journal. 1951 Apr 1;41(4):613–9.
- Nakayama Y, Ohno M, Yonemura S, Uozumi H, Kobayakawa N, Fukushima K, et al. A case of transient 2:1 atrioventricular block, resolved by thyroxine supplementation for subclinical hypothyroidism. Pacing Clin Electrophysiol. 2006 Jan;29(1):106–8.
- Wagner G S, ed. Marriott 's Practical Electrocardiography. 9th ed. Williams & Wilkins; 1994.